**PAROI ANTERIEURE DU VAGIN
VUE DE L'INTERIEUR**

**COUPE TRANSVERSE DU VAGIN
ET DE L'URETRE**



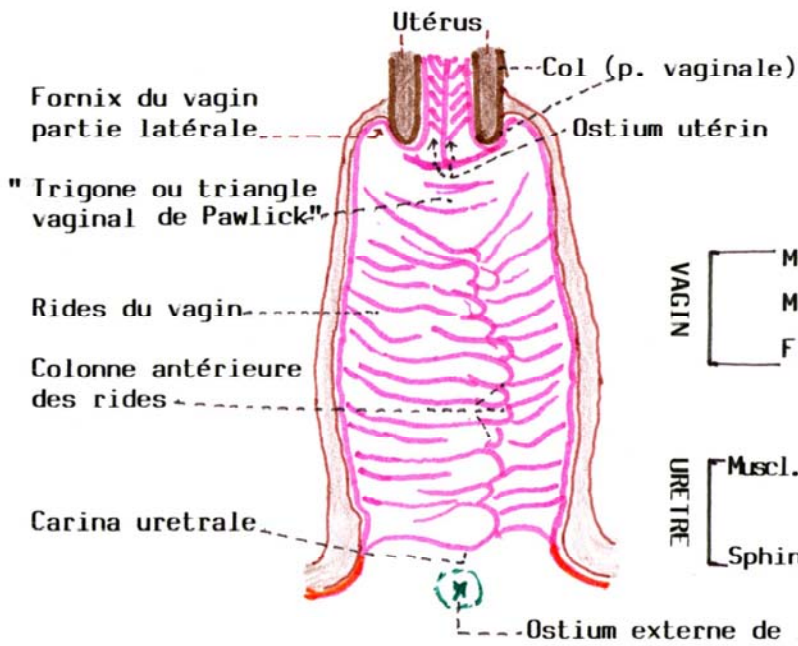

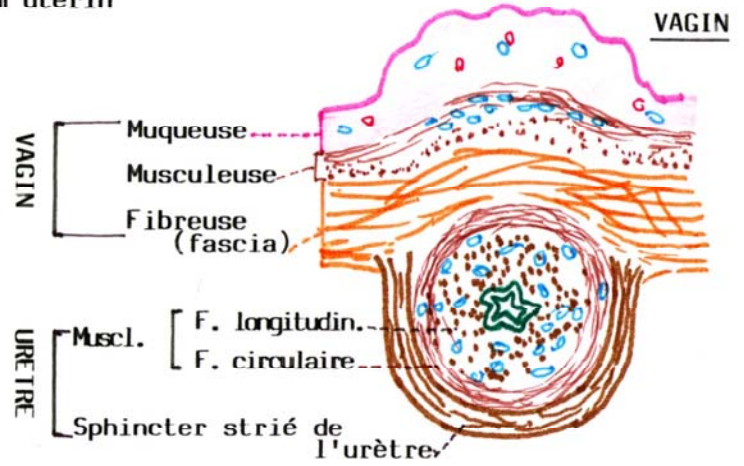

ARTERES DU VAGIN

