NERFS SUPERFICIELS DES ENVELOPPES



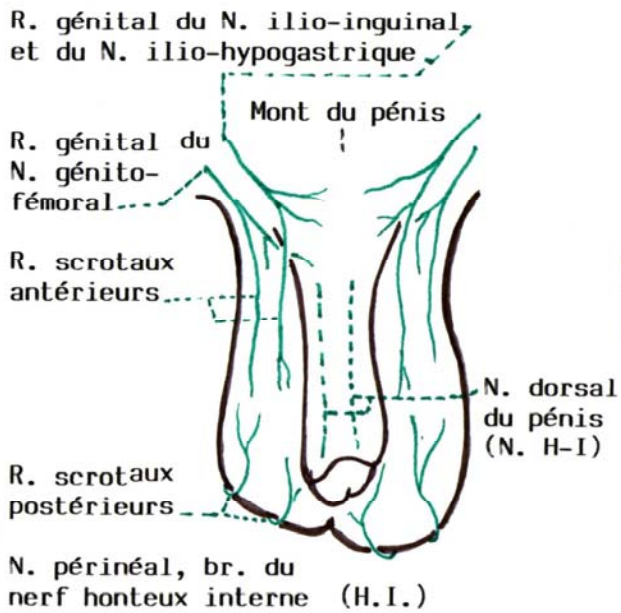

VAISSEAUX SUPERFICIELS



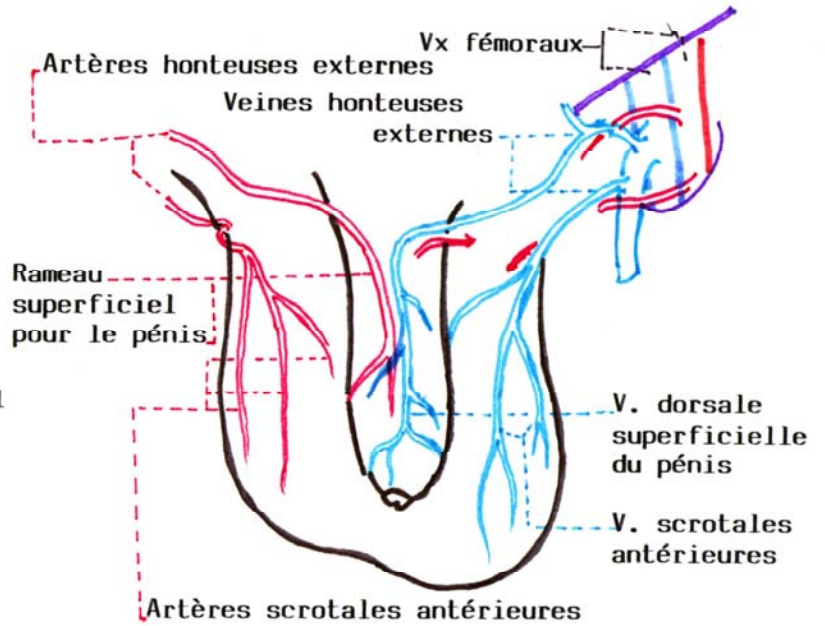

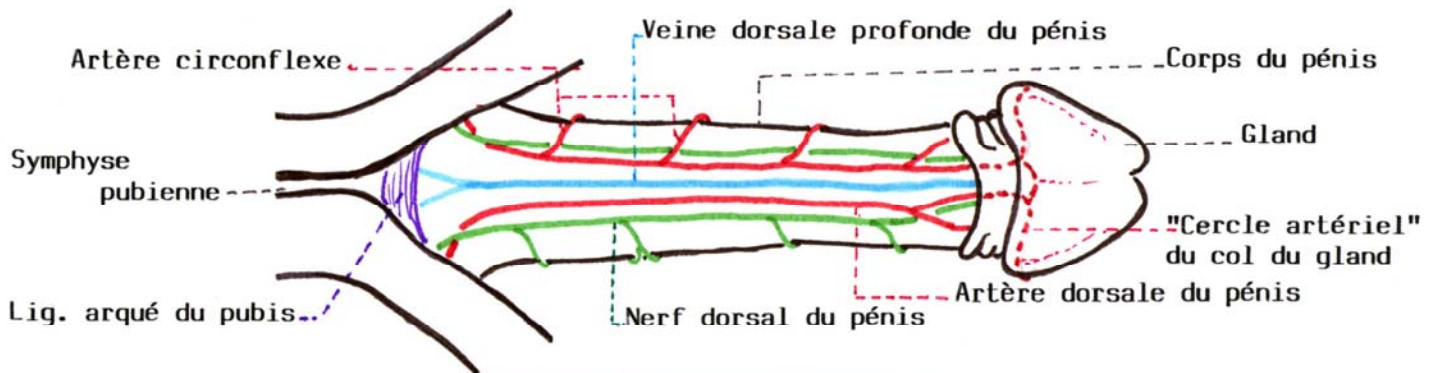

VAISSEAUX et NERFS PROFONDS du PENIS



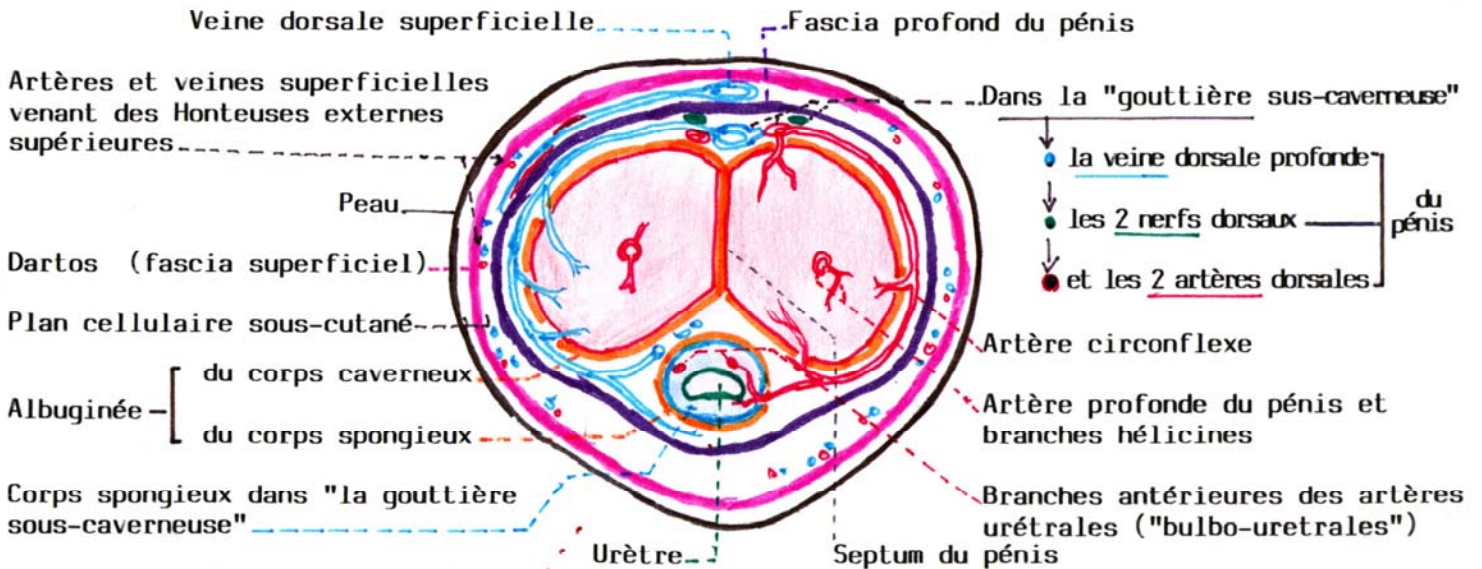

COUPE AXIALE DU PENIS (CORPS)