COUPE AXIALE DU PENIS

EXTREMITES ANTERIEURES DES ORGANES ERECTILES : VUE INFERIEURE



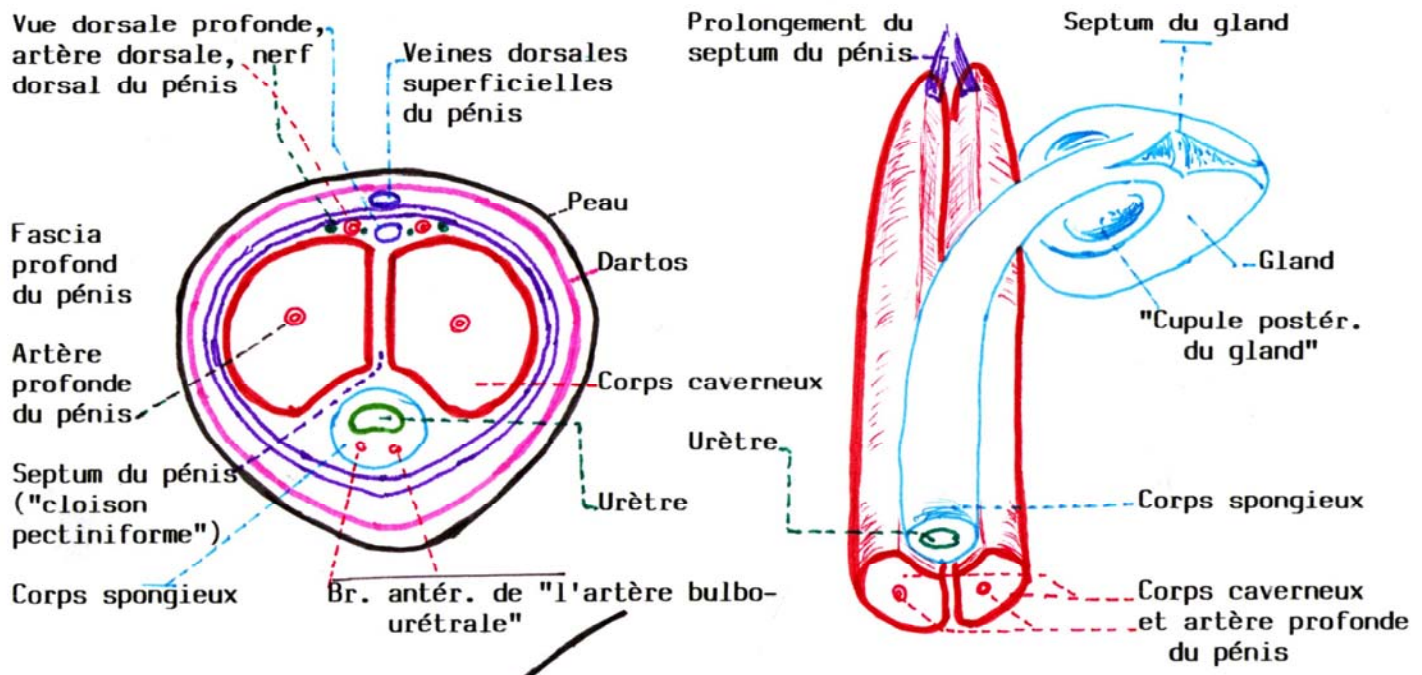

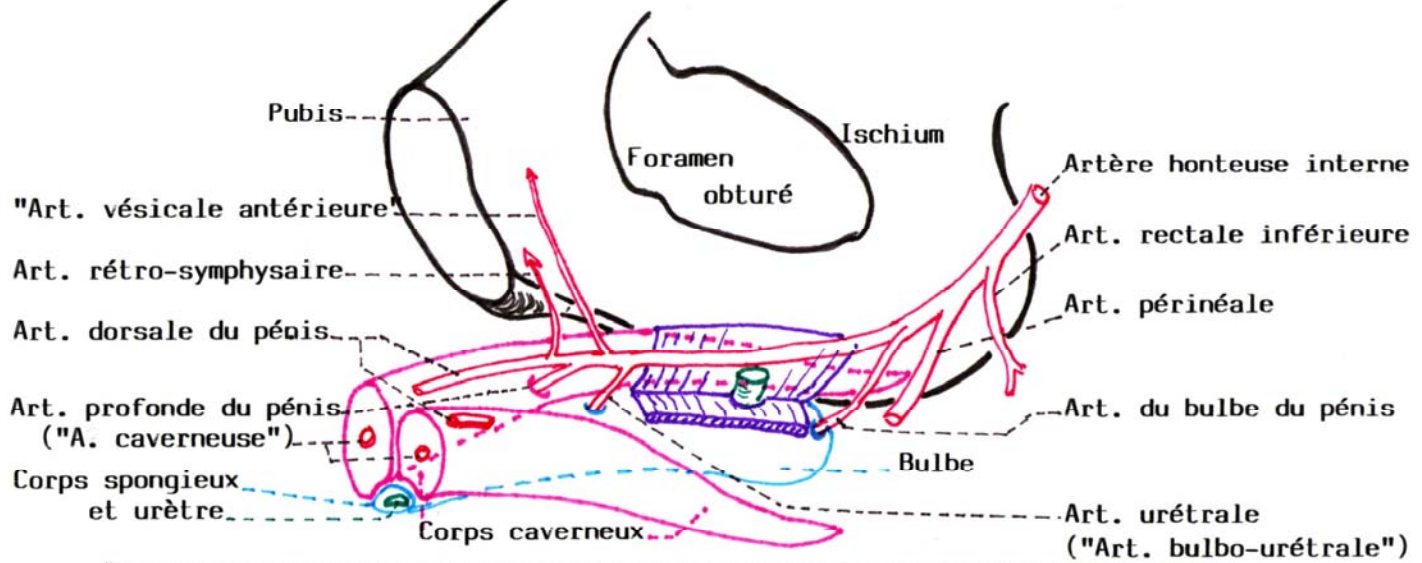

EXTREMITES POSTERIEURES DES ORGANES ERECTILES : LES ARTERES



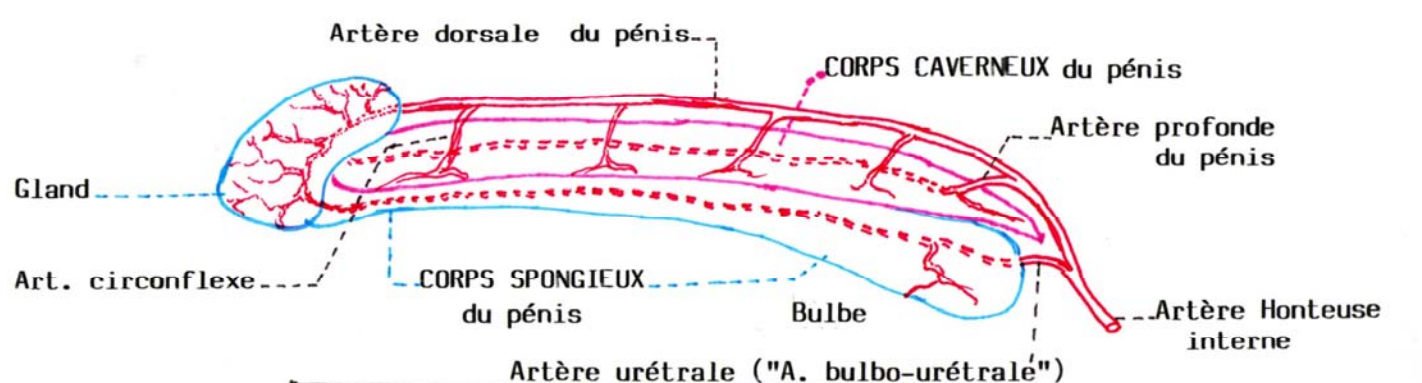

ORGANES ERECTILES : LES ARTERES