**MOELLE EPINIÈRE**

**CORNES (grises) et CORDONS (blancs)**



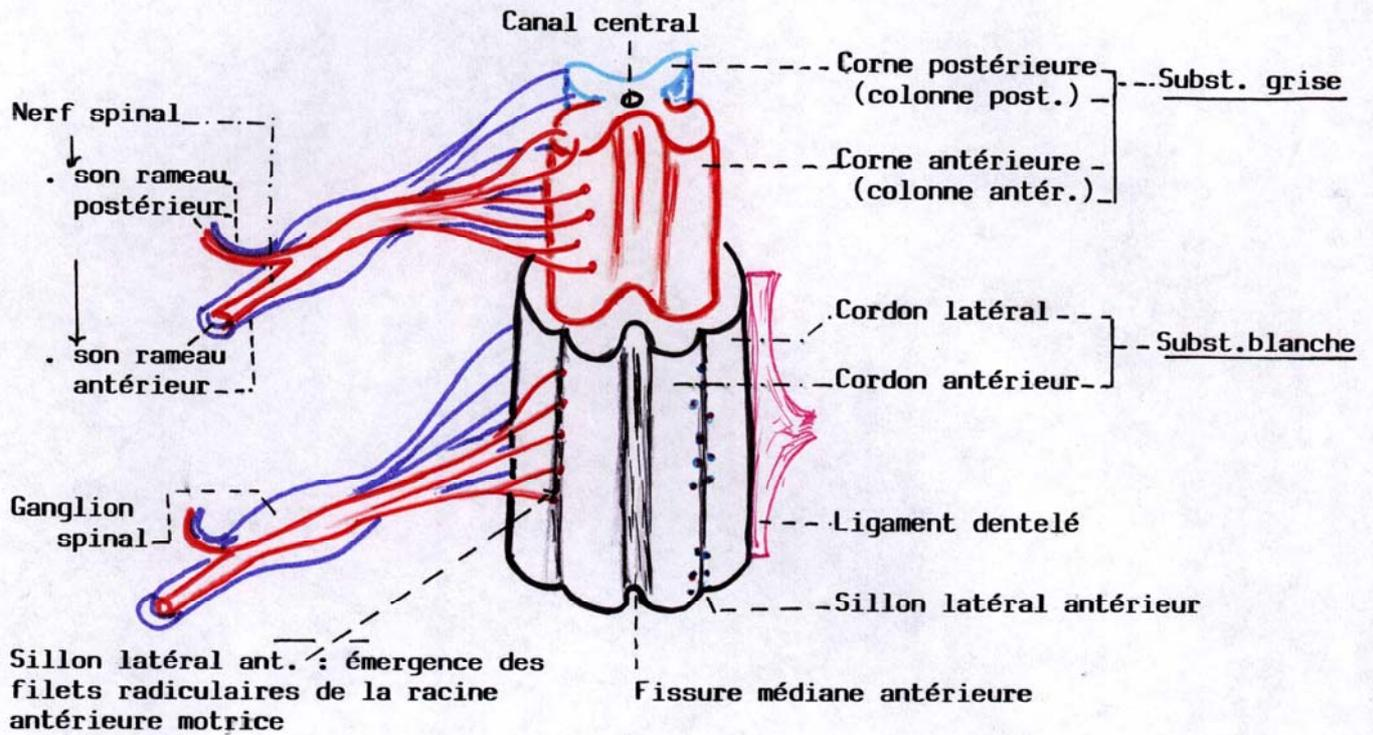

**MOELLE EPINIÈRE et ENVELOPPES MENINGÉES**

