**CORPS CALLEUX et FORNIX**



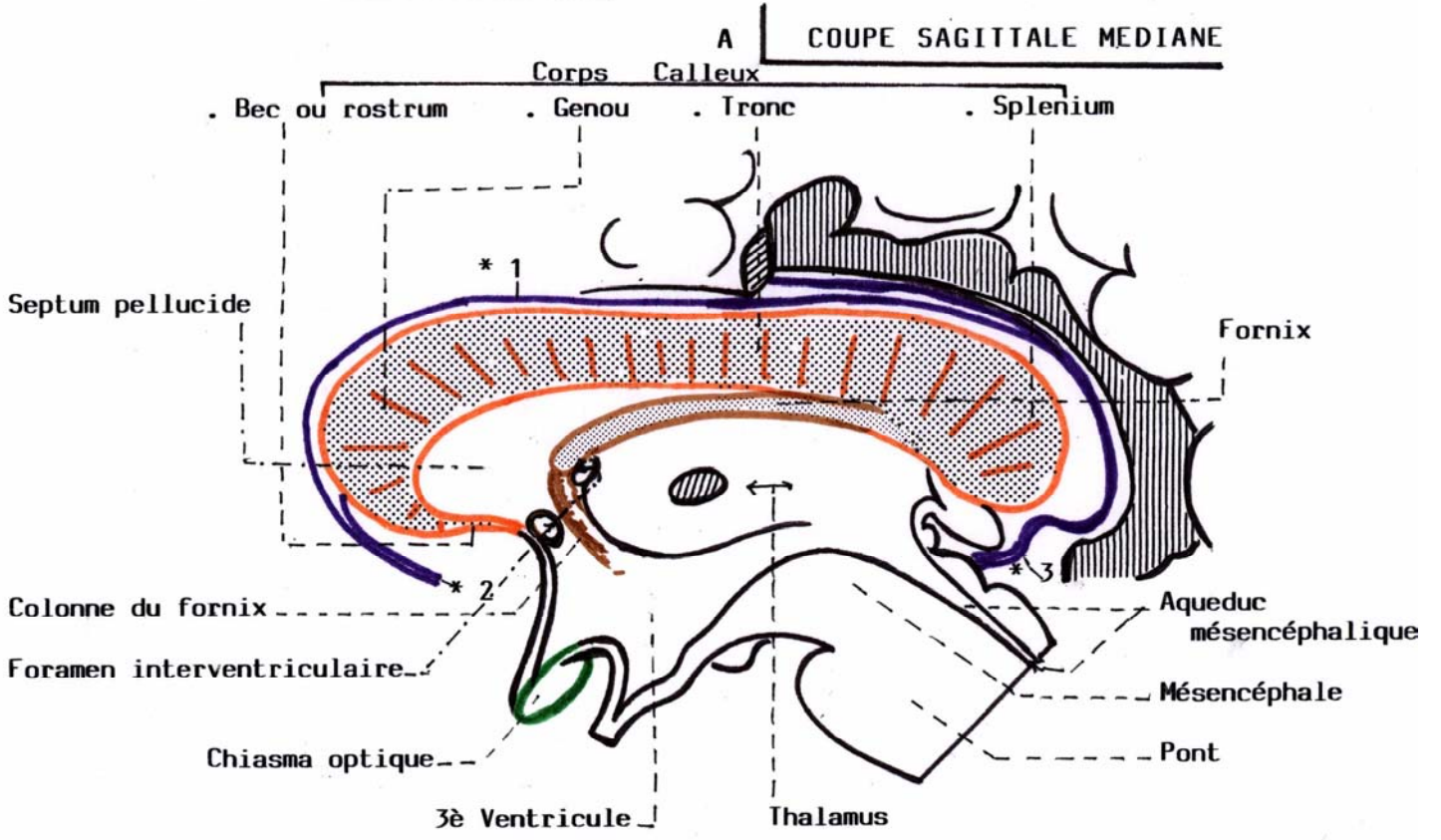

\* 1. Indusium gris ; \* 2. Bandelette diagonale ; \* 3. Gy. fasciolaire

