2 VUES INFÉRIEURES



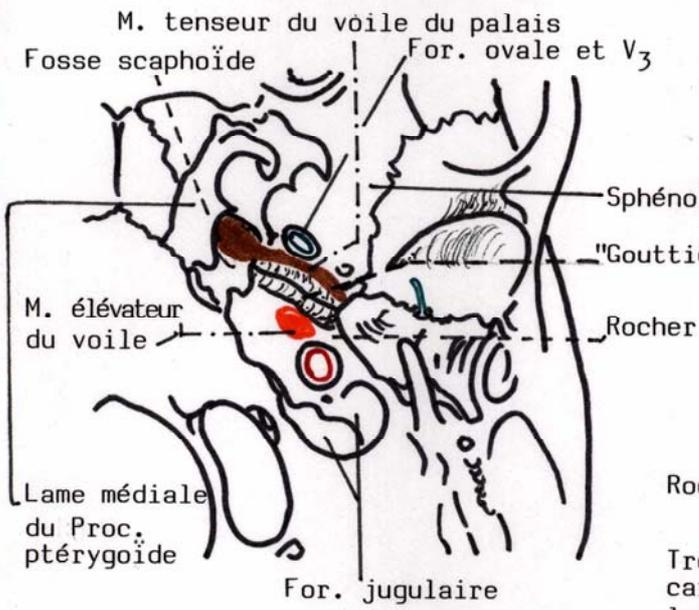

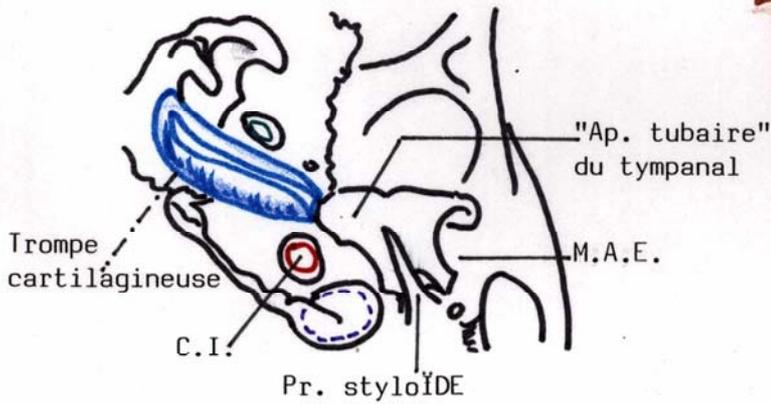

VUE POSTÉRO-INFÉRIEURE



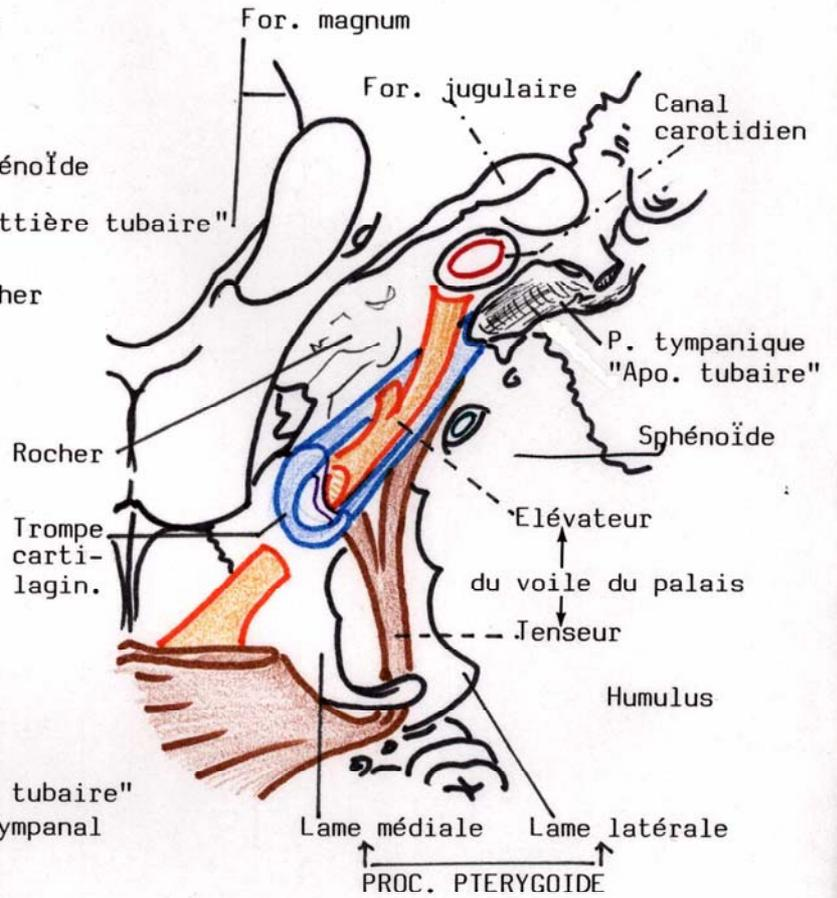

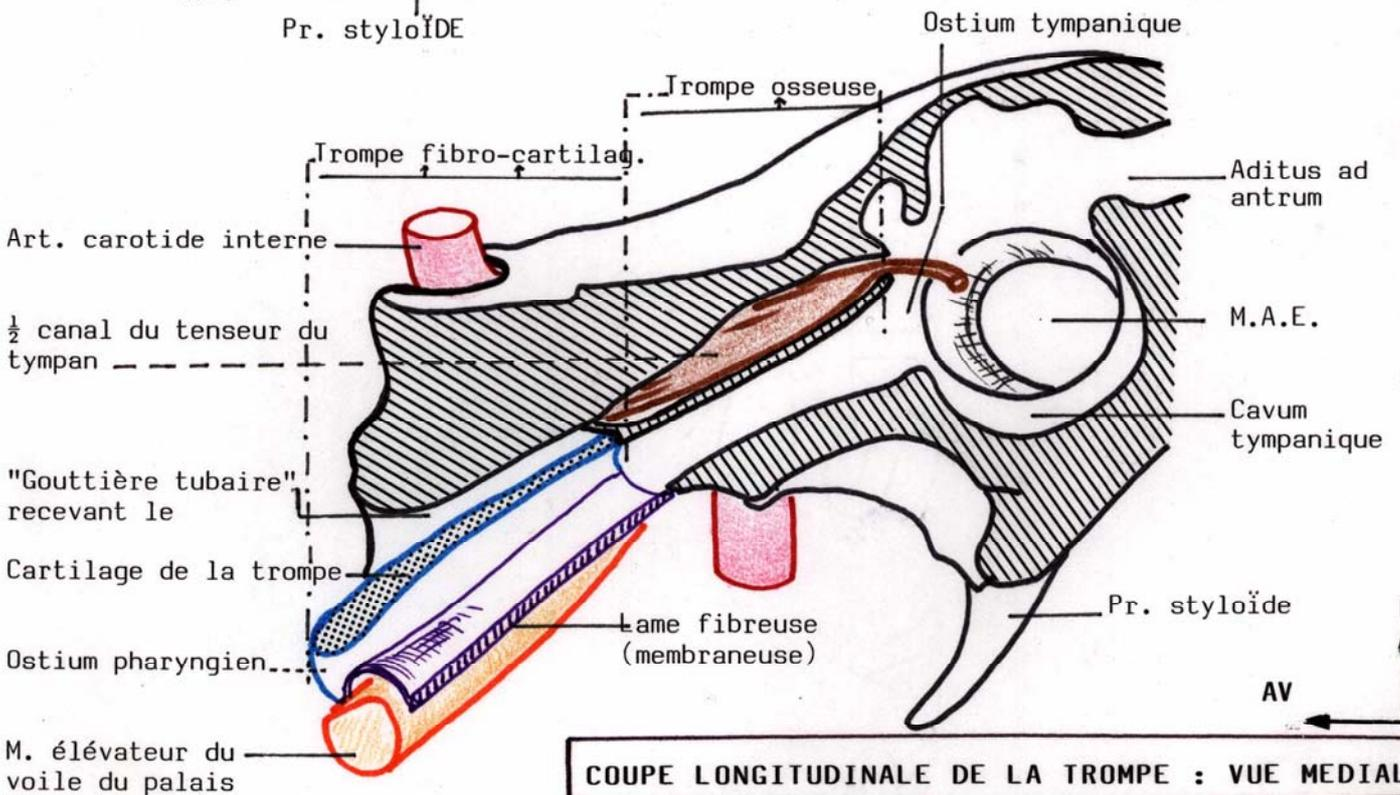

COUPE LONGITUDINALE DE LA TROMPE : VUE MÉDIALE

HT
AV