**INSERTIONS OSSEUSES des MUSCLES PEAUCIERS  
(de la face et du cou)**



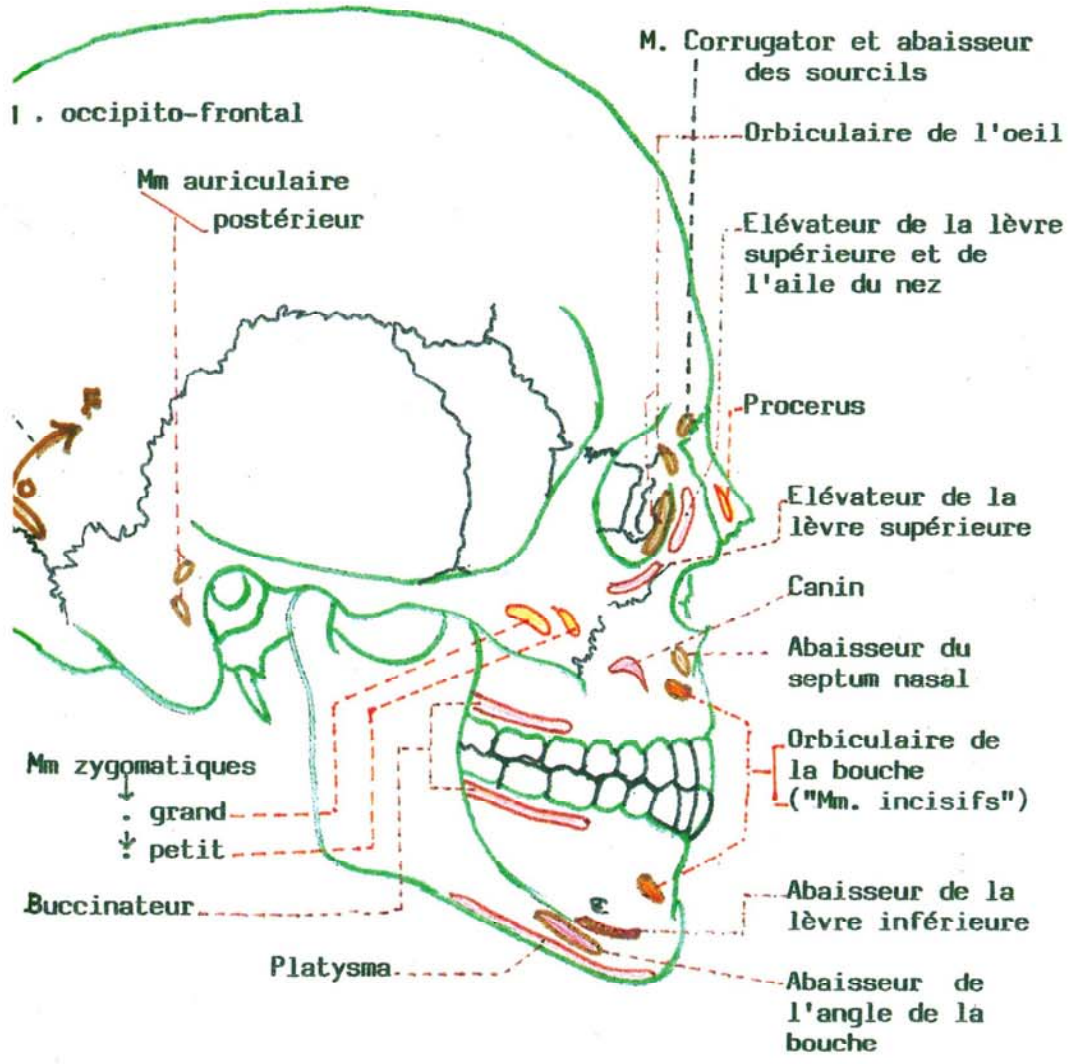

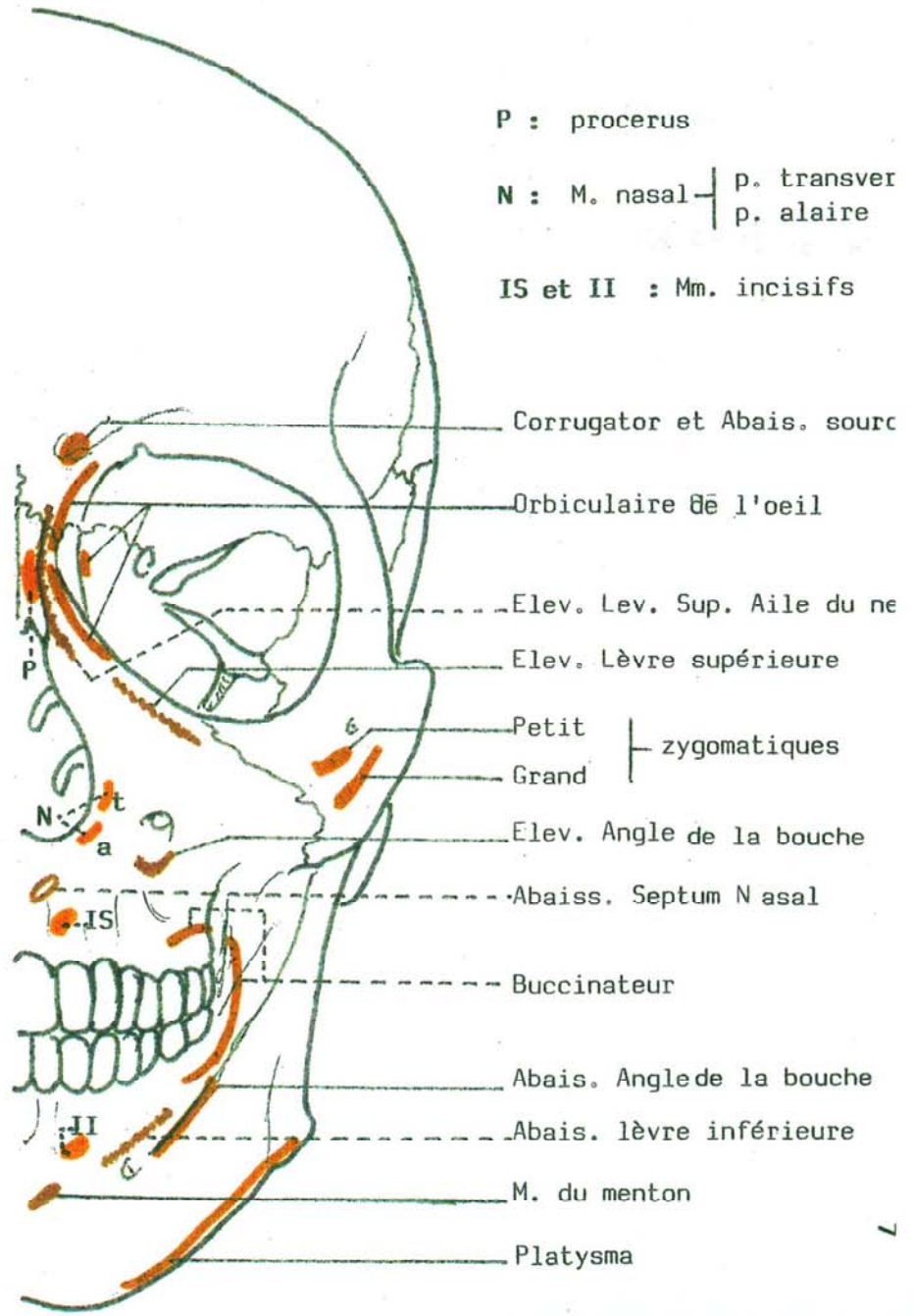

P : procerus  
 N : M. nasal | p. transver  
 | p. alaire  
 IS et II : Mm. incisifs