ORIFICE SUPERIEUR DU THORAX : VUE SUPERIEURE



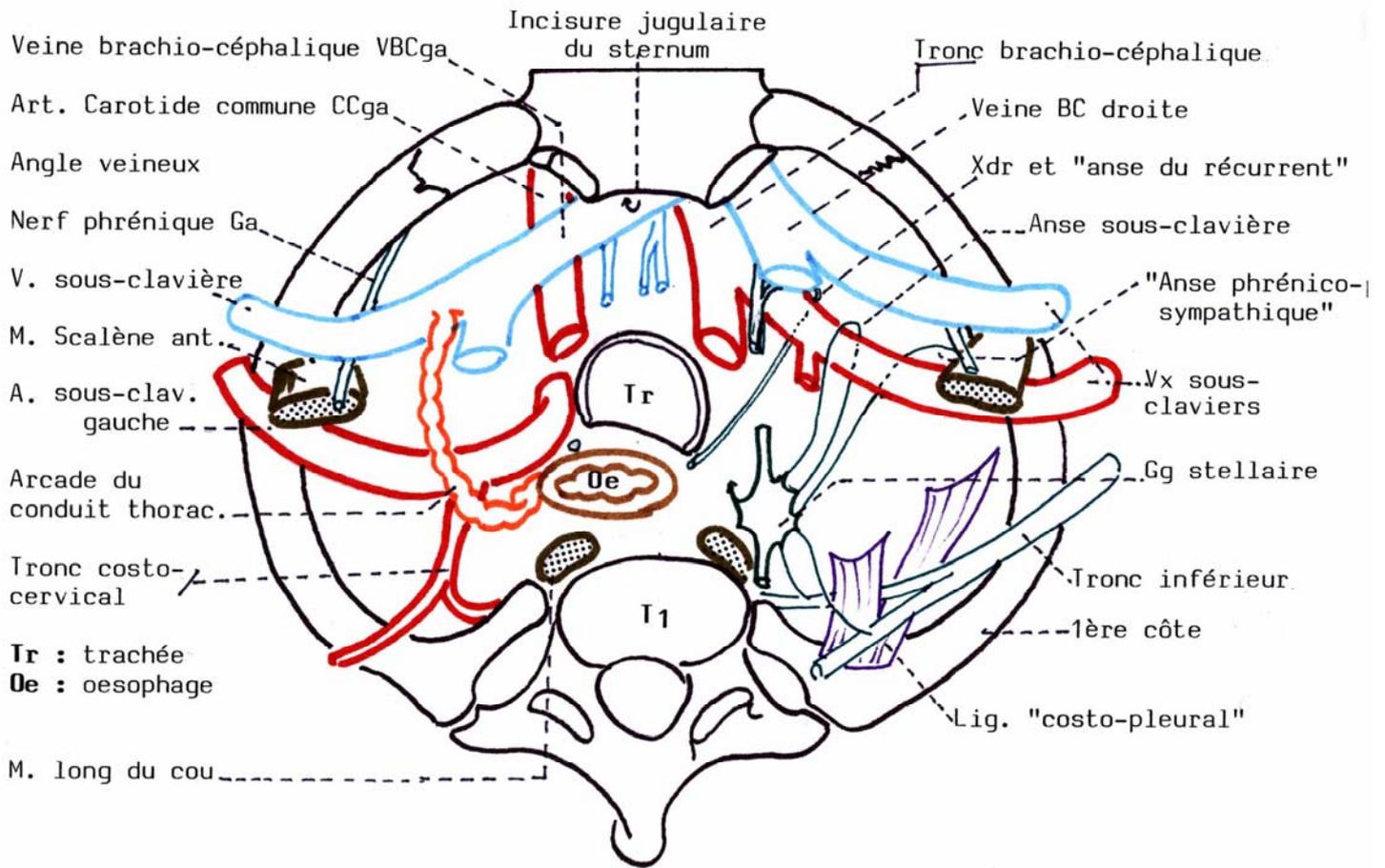

COUPOLE (1) PLEURALE : COUPE SAGITTALE SCHEMATIQUE



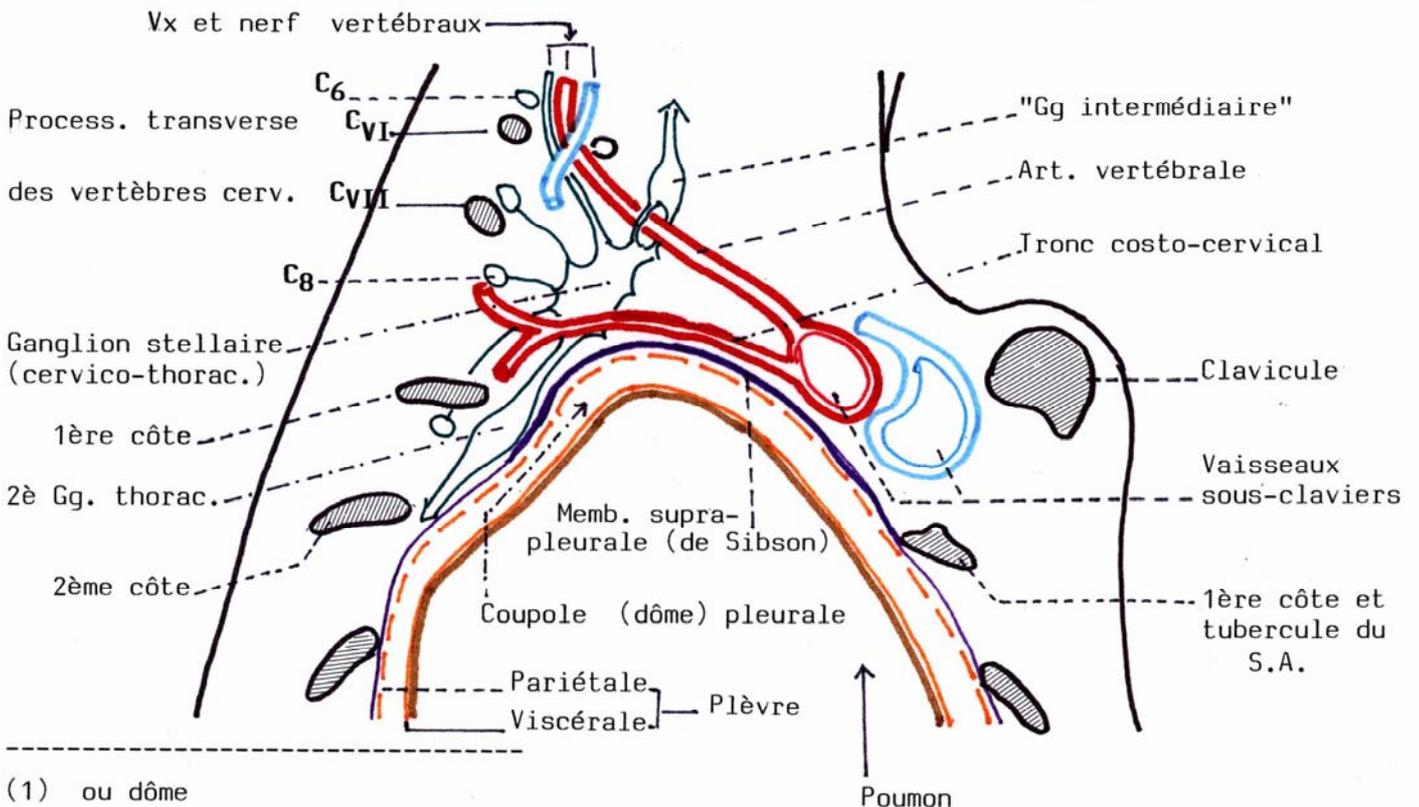

(1) ou dôme