N.A.

ARTERES DE L'OESOPHAGE

B. VUE POSTERIEURE

croisement aorto-bronchique

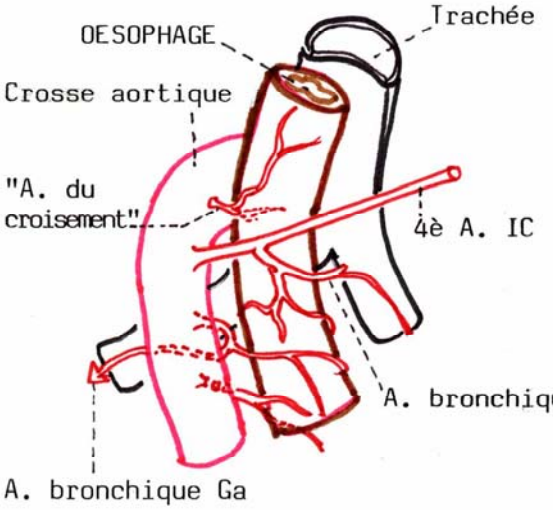

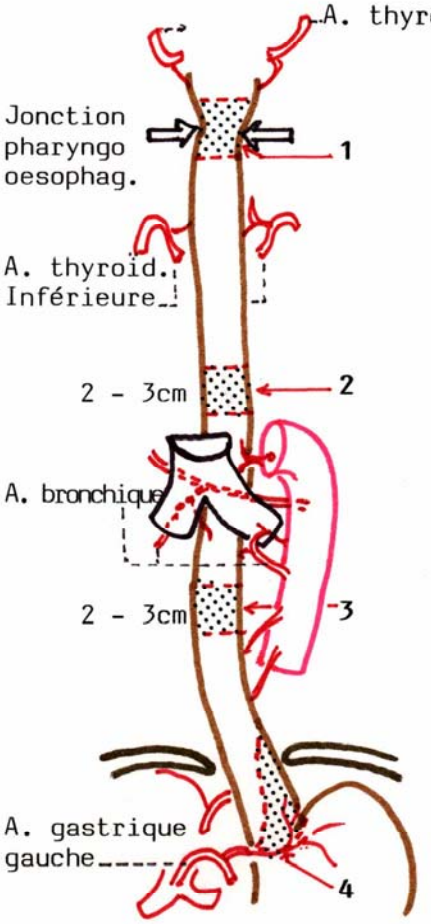

A. VUE ANTERIEURE

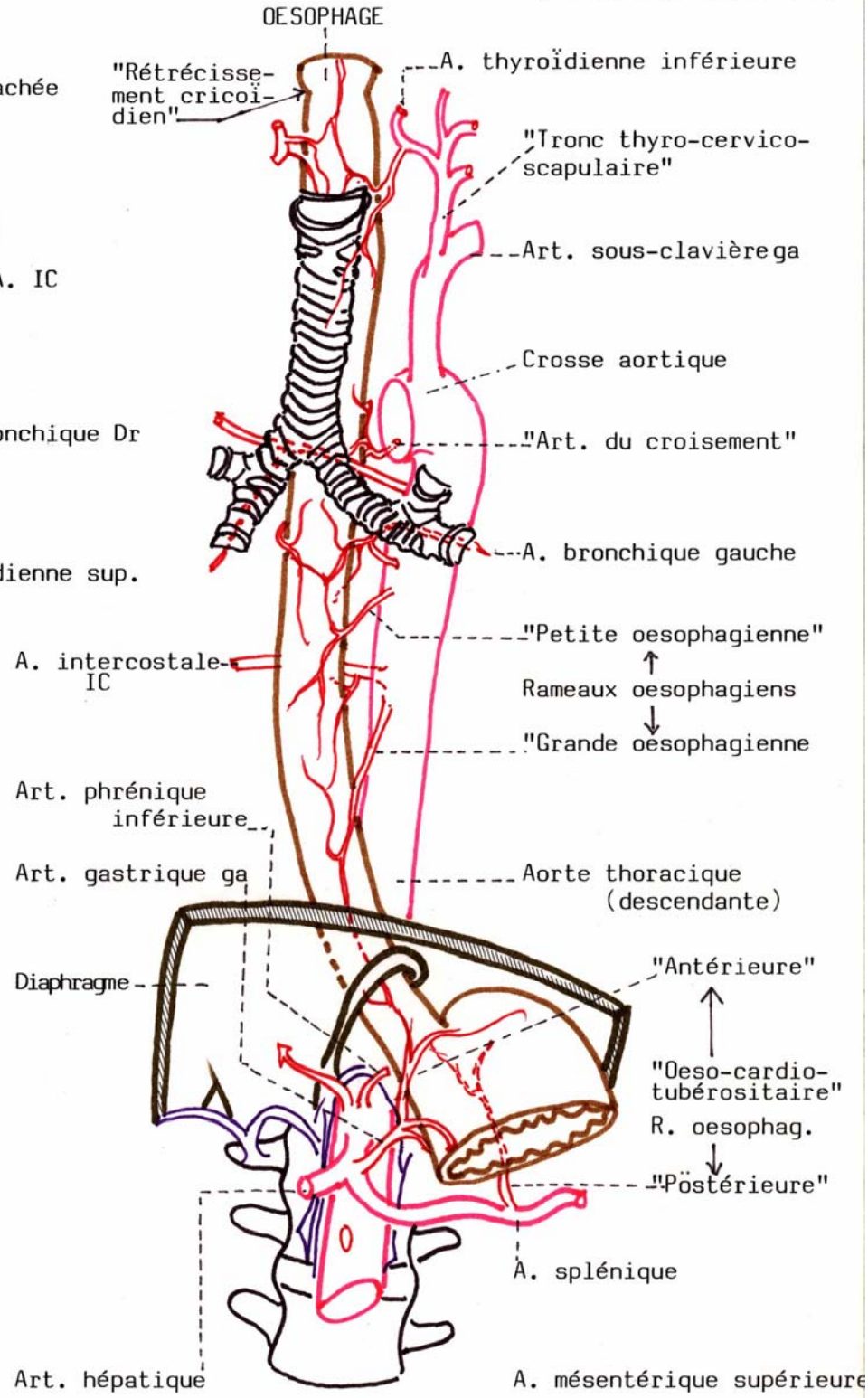

C. VUE ANTERIEURES

1, 2, 3, 4 : ZONES MAL VASCULARISEES