ARTERE PULMONAIRE ET AUTRES GROS VAISSEAUX

VUE ANTERIEURE



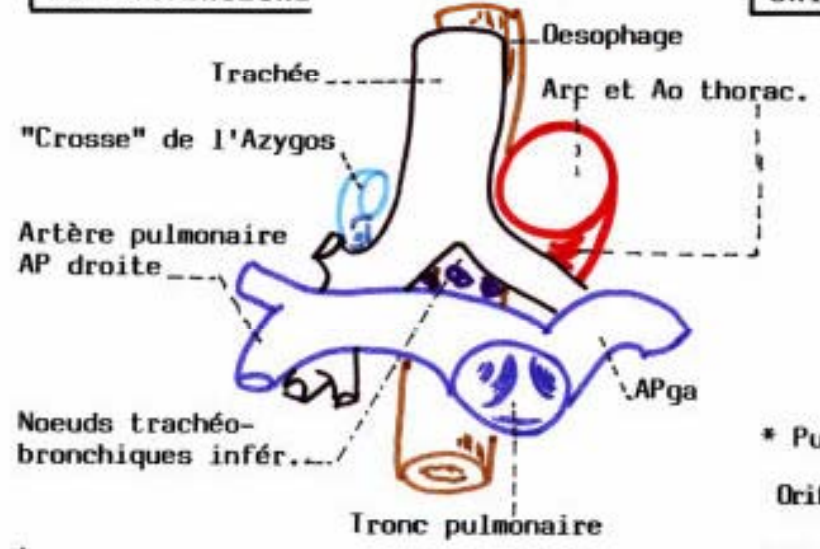

ORIFICES ARTERIELS ET AV



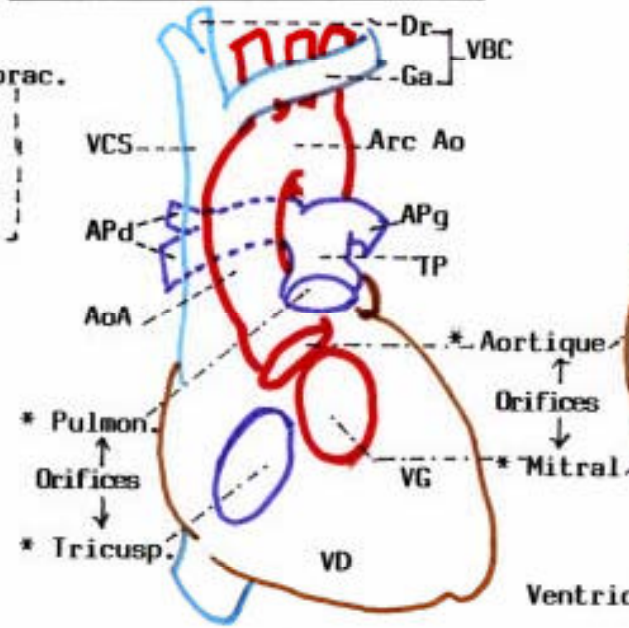

BASE DES VENTRICULES : VUE POSTERIEURE



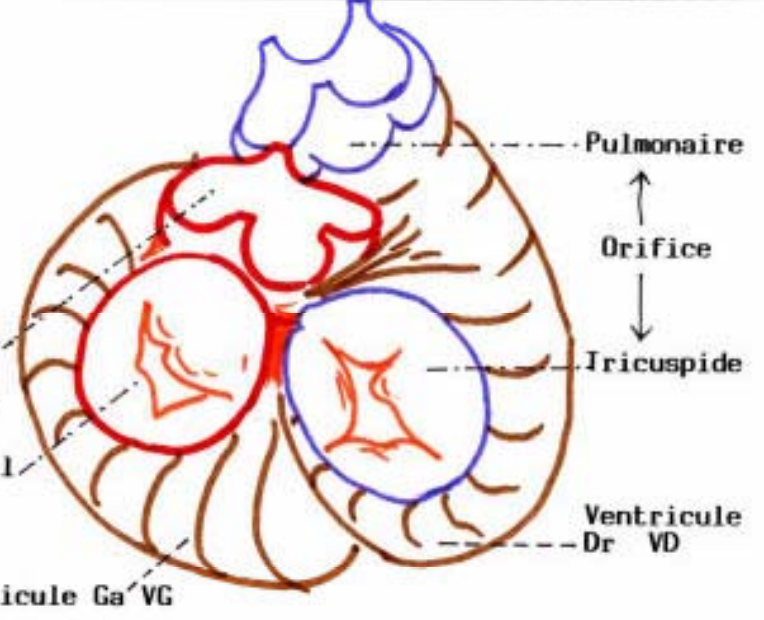

PEDICULE ARTERIEL



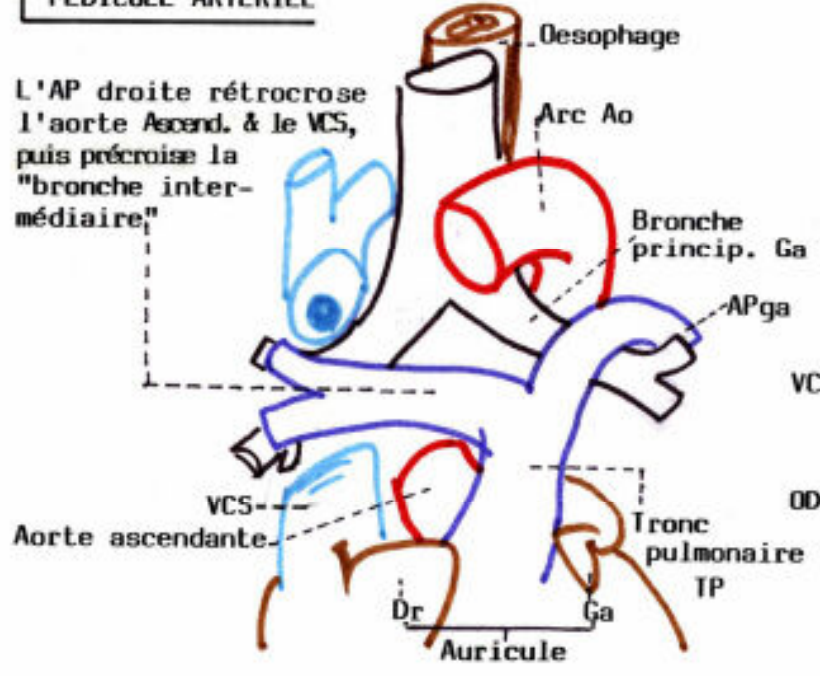

RX de FACE du COEUR



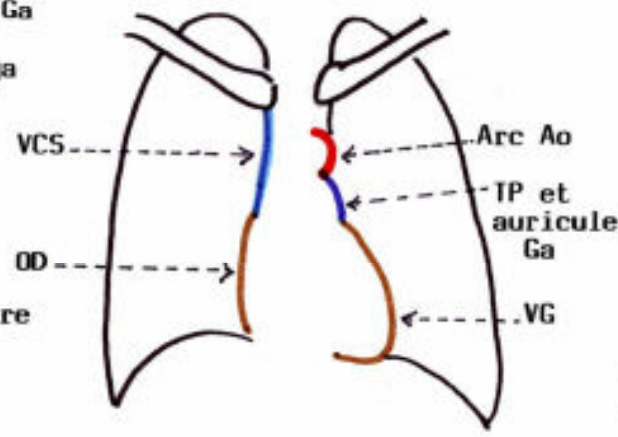

PROJECTION ANTERIEURE

