TRIANGLE LOMBAIRE (de Jean-Louis PETIT)
(point faible de la paroi abdominale)



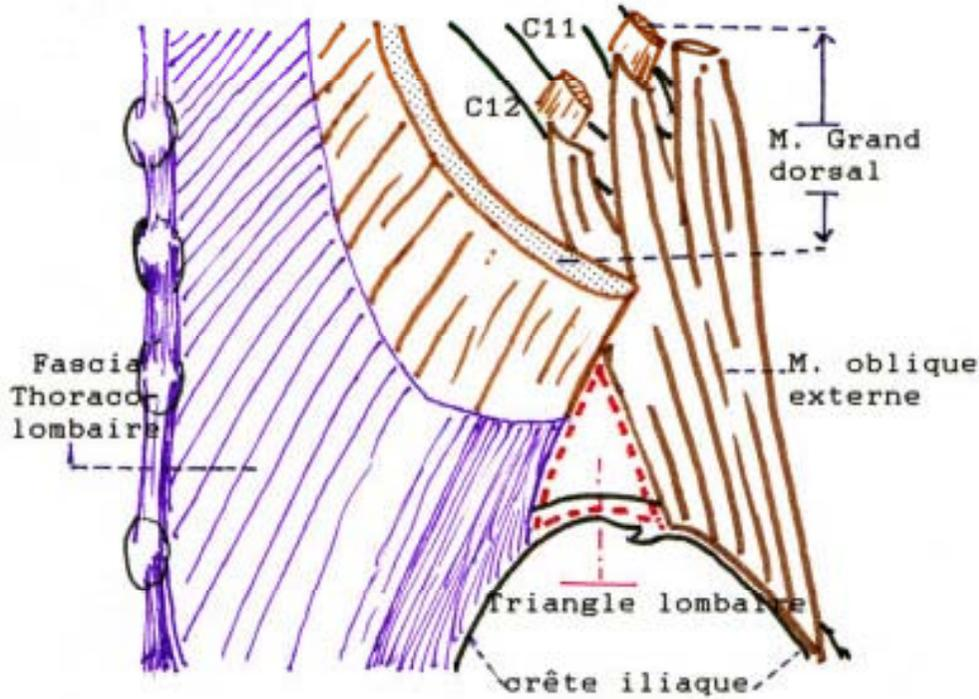

COUPE OBLIQUE PASSANT PAR LE 9ème ESPACE INTERCOSTAL



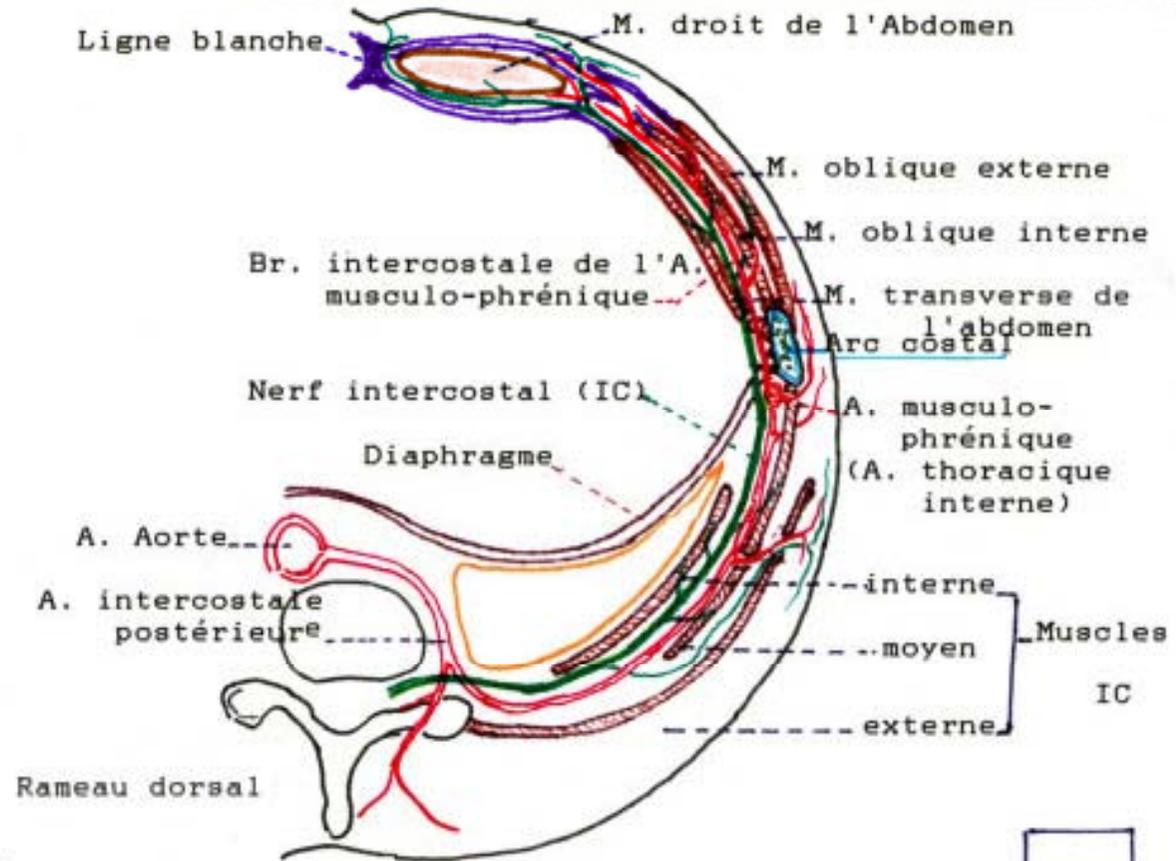

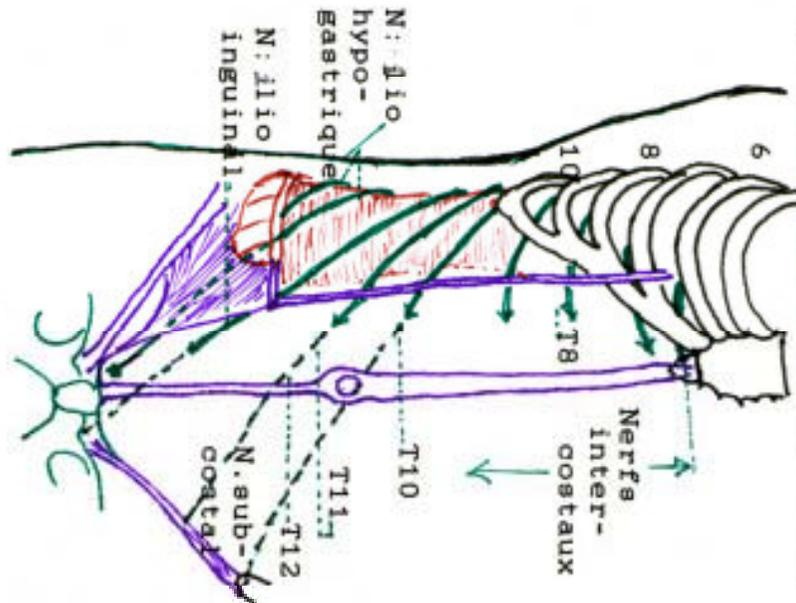

INNERVATION DE LA PAROI ABDOMINALE : VUE ANTERIEURE



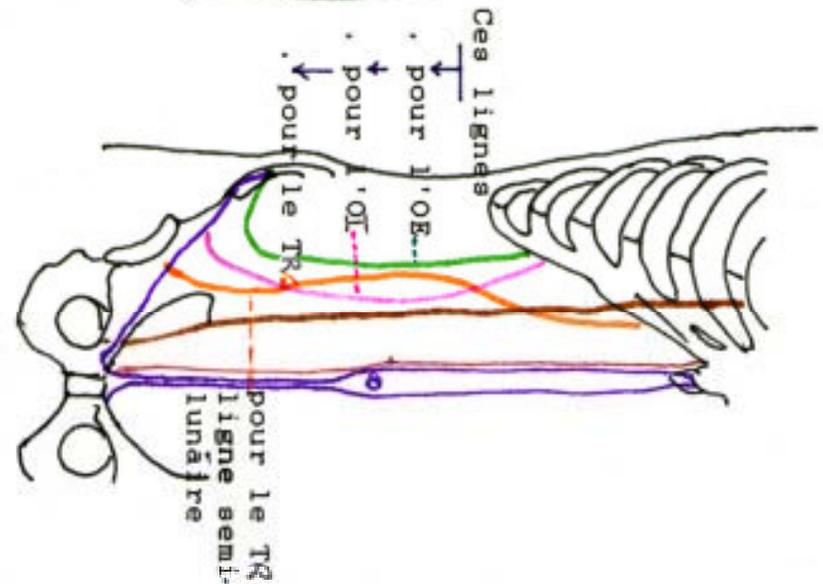

LIGNE DE JONCTION MUSCULO-APONEVROTICQUE DES 3 MUSCLES LARGES DE L'ABDOMEN