LE VAISSEAU EFFERENT : LES VEINES HEPATIQUES

VUE ANTERO-SUPERIEURE

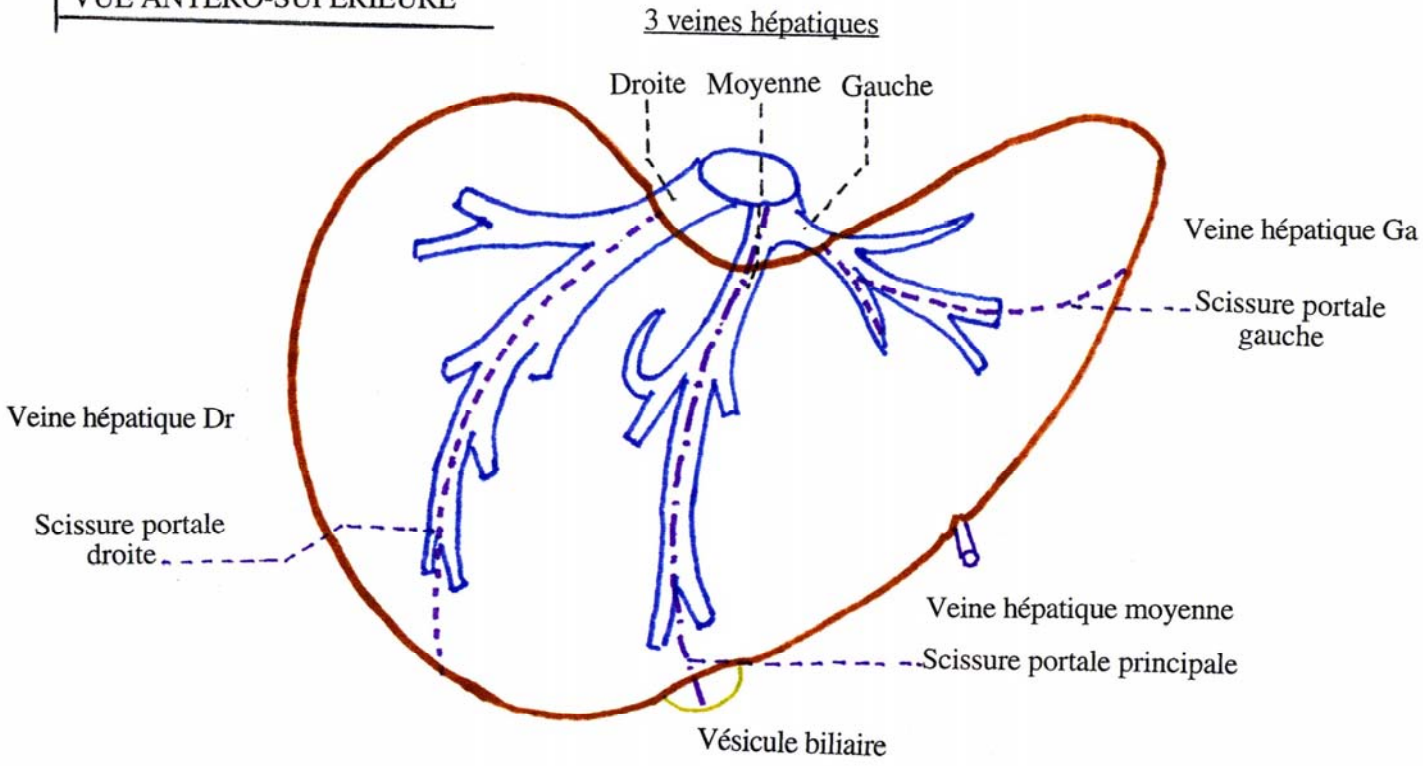
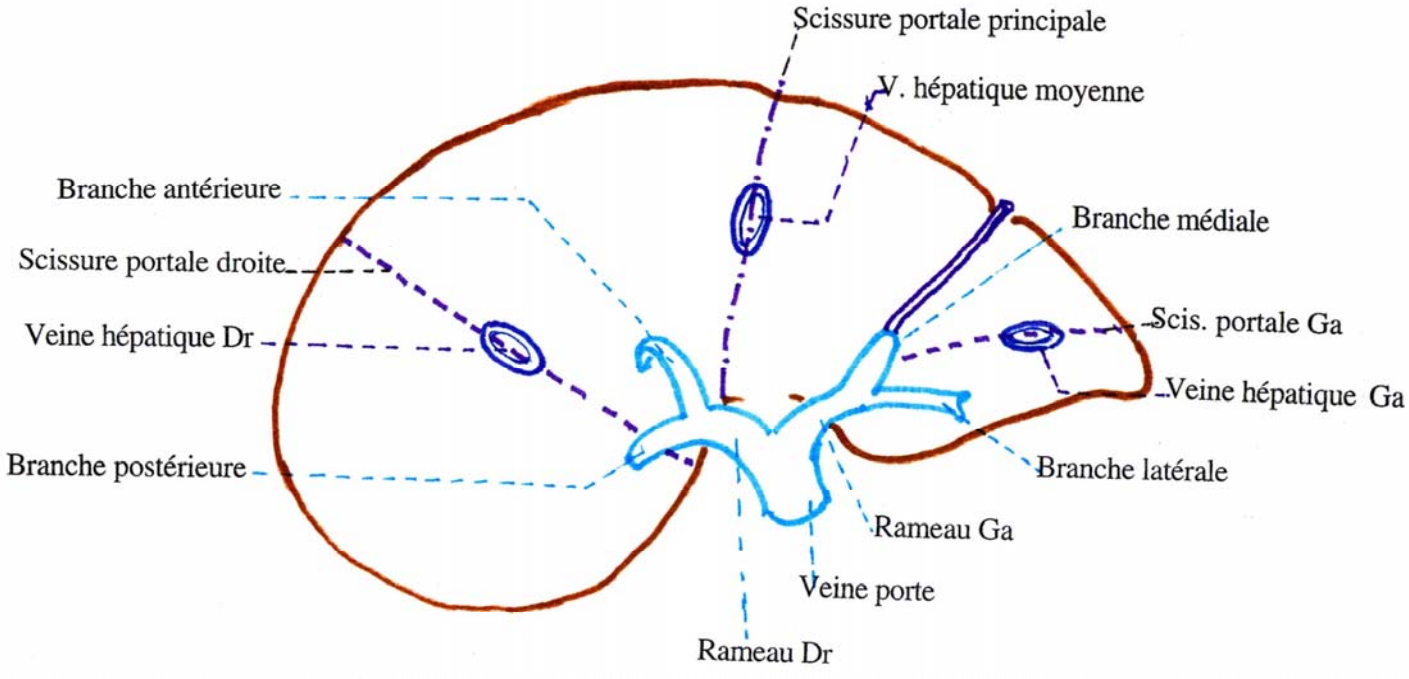
COUPE FRONTALE DU FOIE PASSANT PAR LES DIVISIONS DE LA VEINE PORTE