SEIN

LIGNE MAMMAIRE

Joint les racines des 2 membres supérieur et inférieur

Polymastie = seins surnuméraires

La ligne mammaire (ou "lactée") dérive de la crête mammaire de l'embryon (4è semaine)

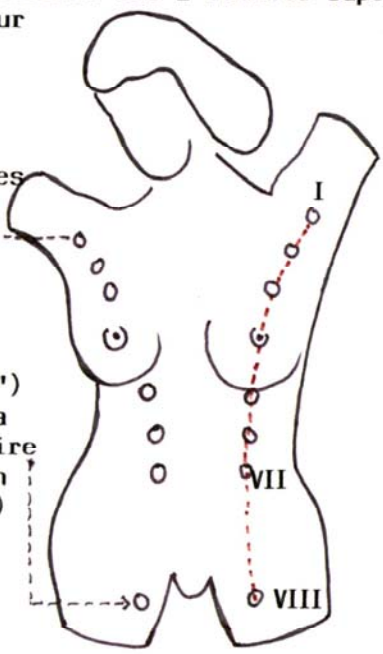

("Schéma de William")

FORMES DES SEINS

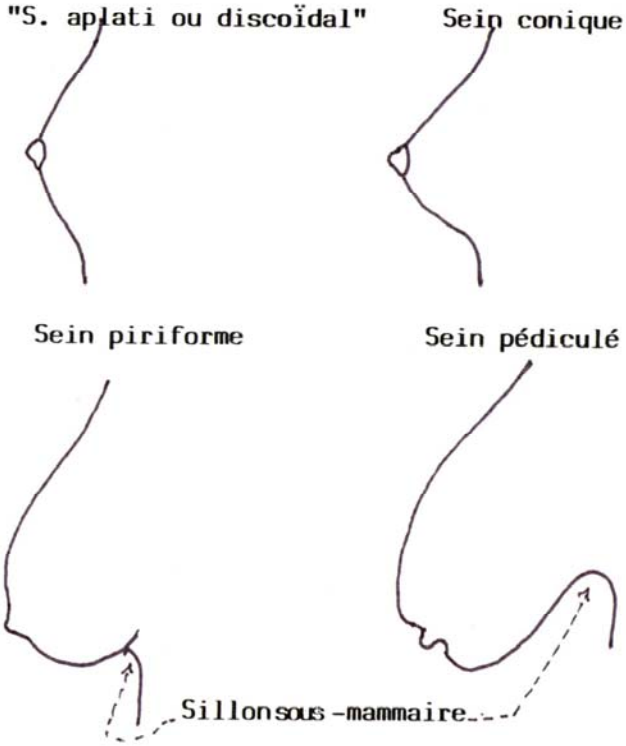

SEIN chez la FEMME

COUPE SAGITTALE

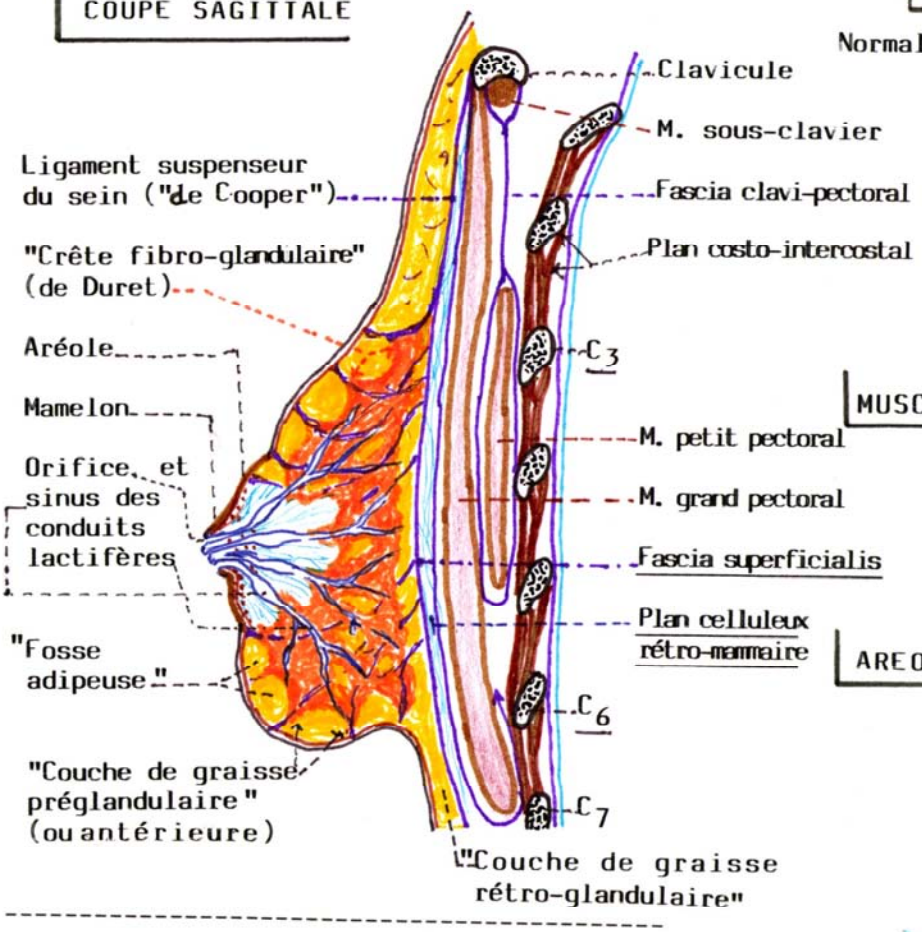

TYPES DE MAMELON

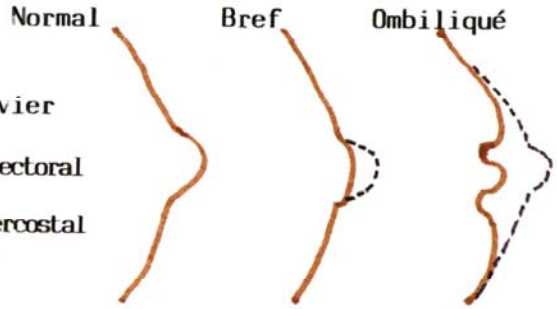

MUSCLE "AREOLAIRE"* (thélotisme)

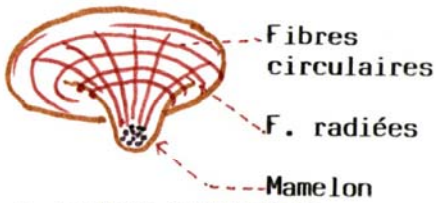

AREOLE de FEMME ENCEINTE

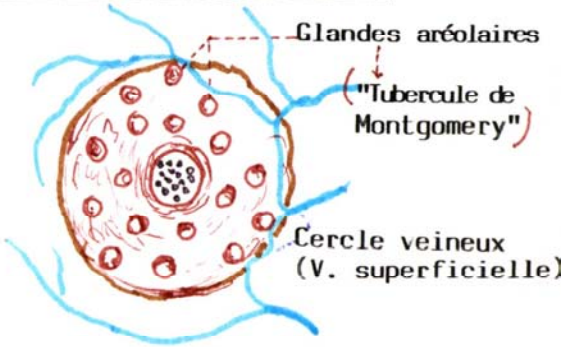

---

* Ce muscle est appelé sphincter de la papille en anatomie vétérinaire)